NORMAL SKIN



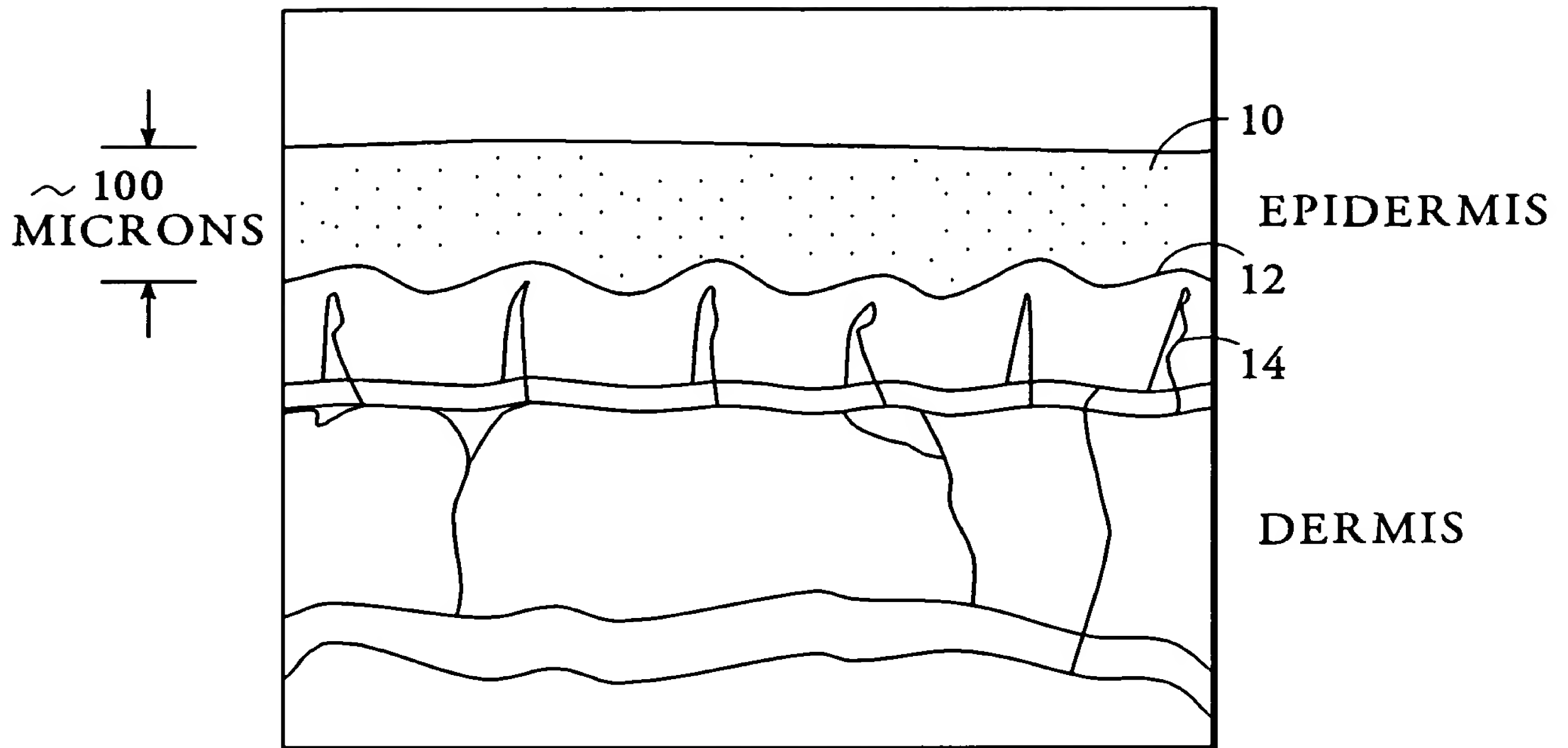

PSORIATIC SKIN

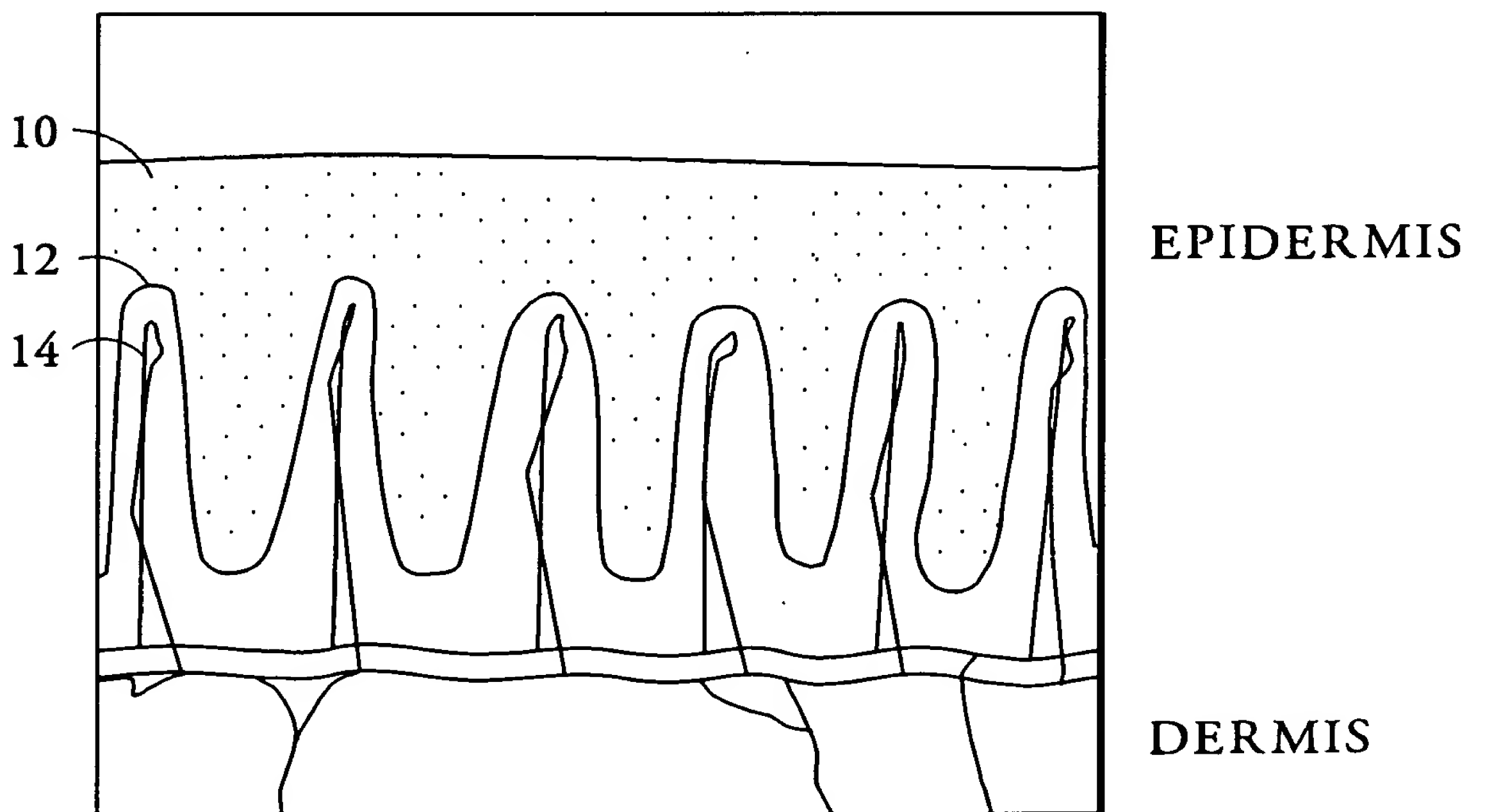

FIG. 1

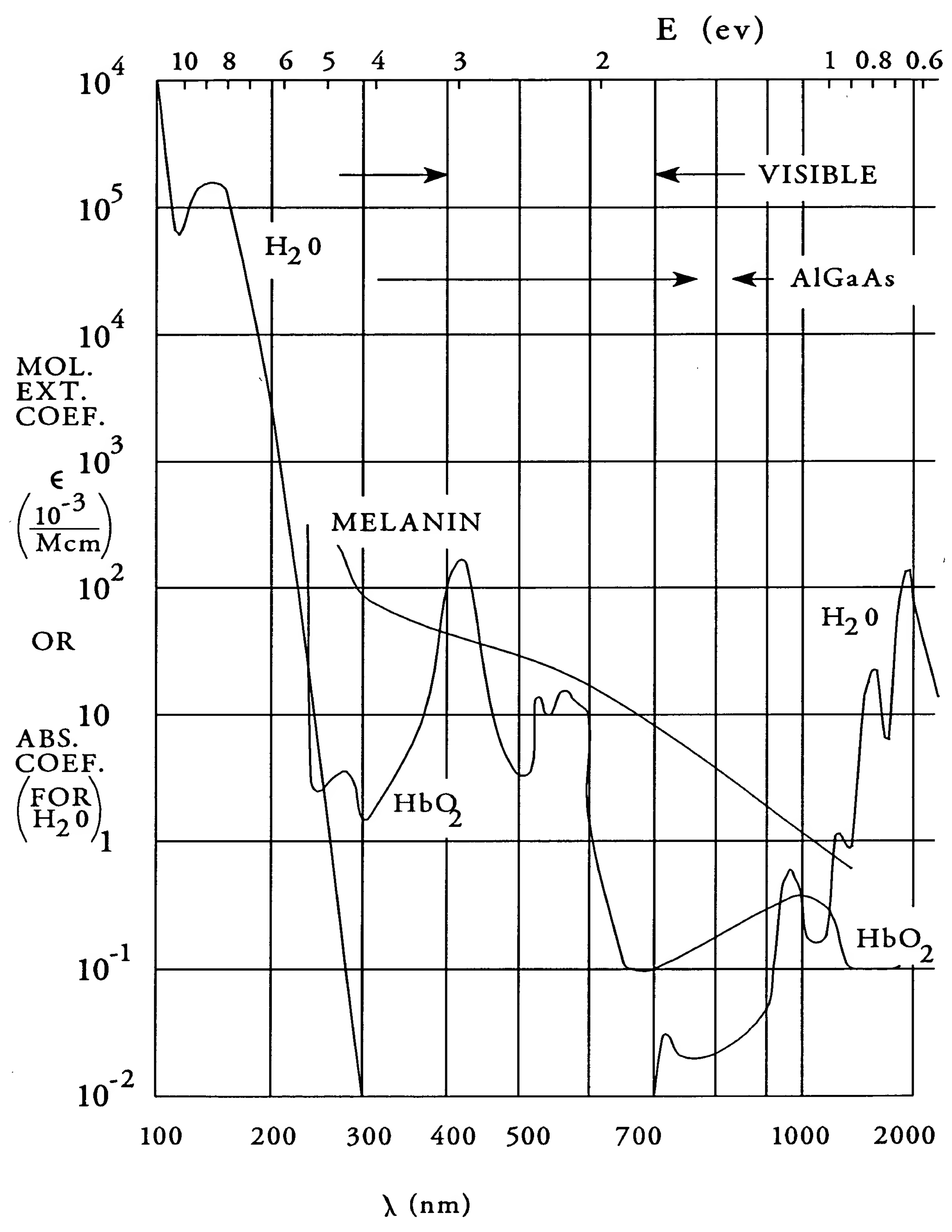

FIG. 2

BLOOD VESSEL
TEMPERATURE
RISE

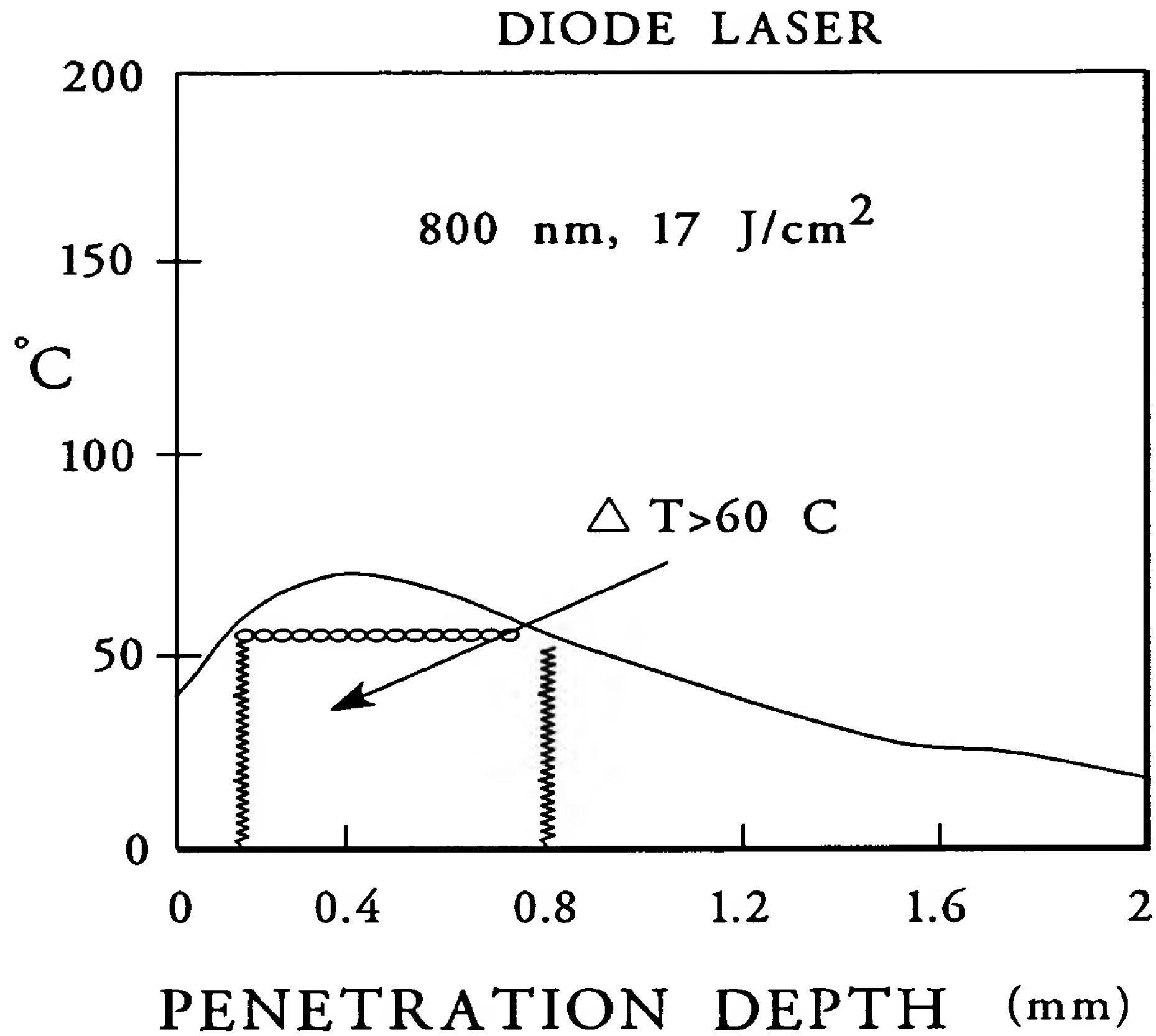

FIG. 3a

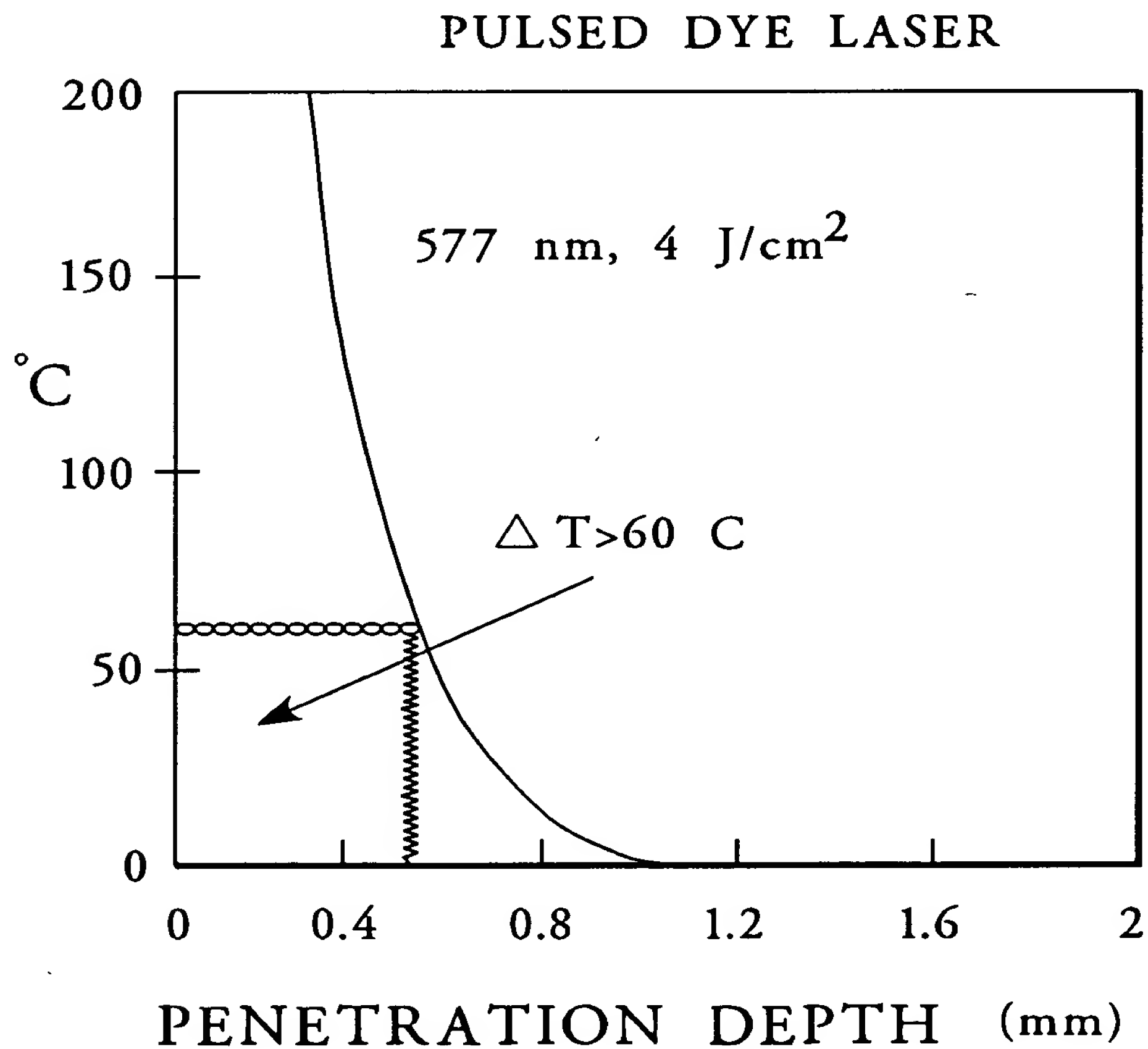

FIG. 3b